Introducing the left coronary artery

Four main views of the LCA

LAO caudal (spider) view



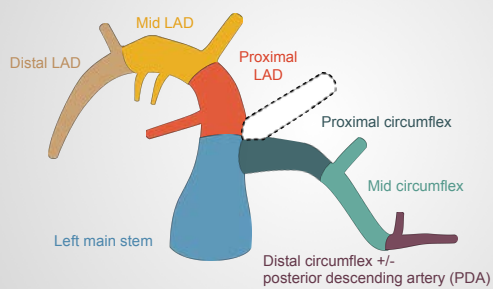

RAO caudal view



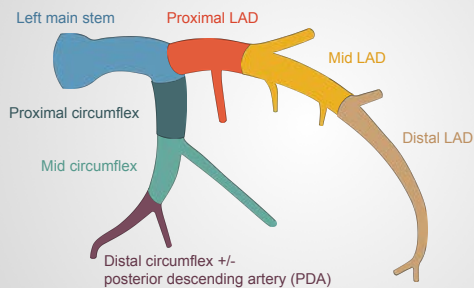

LAO cranial

